

COMBINATION THERAPY OF SHAVE EXCISION, INTRALESIONAL STEROID INJECTION, AND TOPICAL IMIQUIMOD IN THE TREATMENT OF EAR KELOID

Otology

Submitted : 25.06.2019

Accepted : 30.07.2019

Published : 30.07.2019

Süha Ertuğrul¹, Habibullah Aktaş¹, Gökşen Ertuğrul¹¹ Karabük Üniversitesi Tıp Fakültesi

Özet

KULAK KELOİDİ TEDAVİSİNDE, SHAVE EKŞİZYON, İNTRALEZYONEL STEROİD ENJEKSİYONU VE TOPIKAL İMIQUIMOD KOMBİNASYON TEDAVİSİ DAVİ

Keloidler, anormal iyileşmenin neden olduğu benign proliferatif lezyonlardır. Keloidlerin tedavisi yüksek nüks oranları nedeniyle çok zordur. Keloidlerde, lezyon büyüklüğüne, lokalizasyonuna ve önceki müdahalelere göre değişebilen birçok tedavi yöntemi vardır. 17 yaşında kadın hasta, kulağına piercing uygulandıktan sonra gelişen posterior aurikuler keloid ile başvurdu. Shave eksizyon, tek seans intralezyonel steroid enjeksiyonu ve altı hafta boyunca günlük topikal imiquimod uygulamasından oluşan üçlü kombinasyon ile tedavi edildi. Bir yıl içinde nüks veya herhangi bir yan etki olmadan çok iyi bir yanıt elde edildi.

Anahtar kelimeler: keloid, shave eksizyon, intralezyonel, steroid, imiquimod.

Abstract

COMBINATION THERAPY OF SHAVE EXCISION, INTRALESIONAL STEROID INJECTION, AND TOPICAL IMIQUIMOD IN THE TREATMENT OF EAR KELOID

Keloids are benign proliferative lesions caused by abnormal healing. Treatment of keloids is very difficult due to high recurrence rates. In keloids, there are many treatment modalities that can vary according to lesion size, localization, and previous interventions. A 17-year-old female patient presented with a posterior ear keloid that developed after piercing into her ear. The shaving excision was treated with a triple combination consisting of single session intralesional steroid injection and daily topical imiquimod application for six weeks. Within one year, a very good response was obtained without recurrence or any side effect.

Keywords: keloid, shave excision, intralesional, steroid, imiquimod

Introduction

Keloids are abnormally proliferative benign lesions caused by exaggerated healing. They create considerable cosmetic problems for the patients. There is also a potential for skin cancer development [1]. Ear is one of the localizations where keloids are frequently seen because it is preferred to wear earrings. Ear keloids are a region that creates a serious cosmetic problem as it is in a visible region and also poses a challenge for the aggressive treatment needed for keloid therapy [2].

We present a young patient with a big keloid in her pinna for two years. She was treated successfully with a combination of shave excision and intralesional steroid injection followed by topical imiquimod application. To the best of our knowledge, this triple combination has never been used in the treatment of auricular keloid in the literature.

Case Report

Corresponding Author: Süha Ertuğrul, Karabük Üniversitesi Tıp Fakültesi Emek Mh. Saray Sk. Altunpark Sitesi B-Blok No:8 Safranbolu
drsuhartugrul@hotmail.com

Ertuğrul S, Aktaş H, Ertuğrul G. Kulak keloidi tedavisinde, shave eksizyon, intralezyonel steroid enjeksiyonu ve topikal imiquimod kombinasyon tedavisi davi. ENTcase. 2019;5(3):155-158

A 17-year-old female patient admitted to the dermatology department with a massive mass complaint behind the right ear (Figure 1).



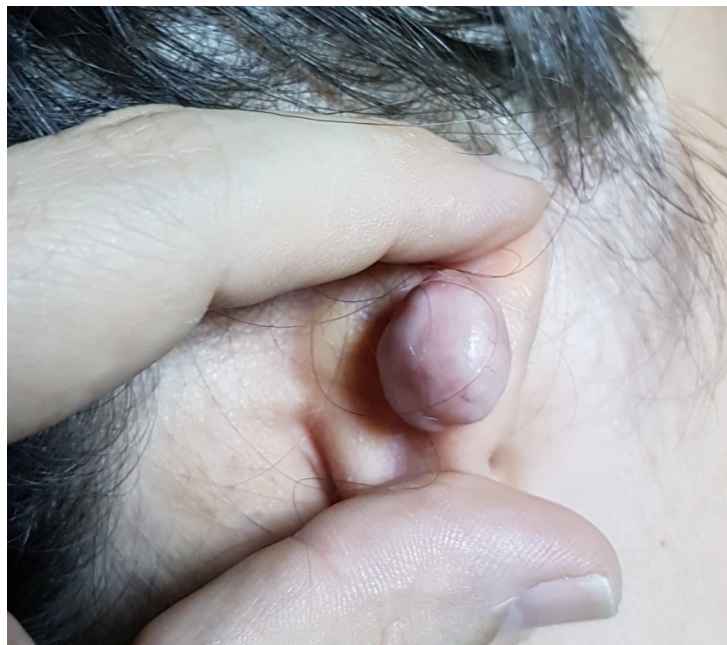

Figure 1

Keloid on the behind of the right ear

She stated that the swelling developed after an ear piercing operation and this swelling increased gradually over the course of two years. The patient with a keloid diagnosis did not benefit from liquid nitrogen freezing, topical and intralesional steroid treatments. Considering the size and localization of the lesion, a combination of shave excision, triamcinolone injection to the base of shaved keloid and daily imiquimod application was carried out. The patient used topical imiquimod daily for six weeks after the operation. There was no complication through the treatment period. No new keloid occurred within one year. The lesion site is flat and slightly red right now (Figure 2).



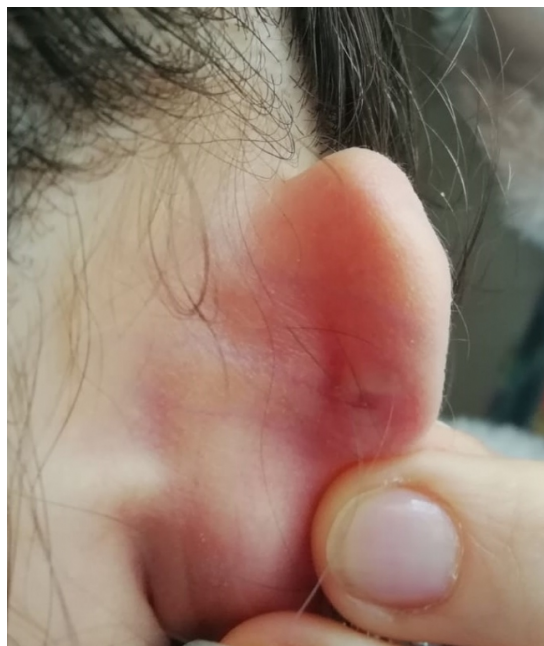

Figure 2

Post-operative first year image of the ear

A written consent form was received from the patient.

Discussion

Keloids are difficult skin lesions to treat. Uncontrolled surgical operations can lead to larger keloids. Prevention of recurrence in keloid treatment should be the main objective. Imiquimod is one of the agents used to prevent recurrence. Imiquimod is a strong inducer of interferon. The possible role of interferon is to suppress the activity of the keloidal fibroblasts that cause keloid formation [3]. Topical imiquimod has been used alone or as part of combined treatments in keloid treatment. In addition to successful results, ineffectiveness reports have also been reported [4-7]. Bermann and Kaufman used imiquimod for eight weeks immediately after surgery and did not detect recurrence [4]. There are other studies showing that use of imiquimod after surgery in the treatment of auricular keloids reduces recurrence as well as our case [5,6]. But there is also a study reporting that topical imiquimod has failed to prevent recurrences after keloid surgery [7]. But the keloids tried to be treated in this study were not at auricula but at the trunk [7].

We performed intraoperative triamcinolone injection into the shaved keloid base in addition to shaving excision and postoperative topical imiquimod treatment in our case. It is often difficult to inject triamcinolone into the keloids due to its hardness. Injecting into the lesion base immediately after excision is much easier than injecting into the keloid. Also, triamcinolone injection into the keloid is not effective without excision in large keloids. When triamcinolone injection is used, we think that the use of topical imiquimod will be sufficient for a shorter period of time than the application of the eight weekly topical imiquimod, which is frequently applied in the literature.

Radiotherapy after surgical excision is an alternative method in the treatment of keloid [8]. However, an optimal protocol for total dose and fractions of adjuvant radiation for ear lobe keloids has not yet been established. Therefore, we did not consider radiotherapy in the treatment of our case. Liu and Yuan [9] suggest that three-fraction electron radiotherapy after excision within 2 days of surgery is a safe and effective protocol for the prevention of earlobe keloid recurrence that can also improve patient compliance and comfort. Ragoowansi et al. [8] applied a single dose of radiotherapy 24 hours after surgical excision. Early radiotherapy after surgical excision

may be preferred, especially in keloid patients who do not benefit from previous treatments and have a high risk of recurrence. However, it has been reported that cancer develops after radiotherapy for keloid treatment, although it is very rare [10].

Conclusion

As a result, we can deal with big challenging keloids using the advantages of all methods in surgical excision combined with triamcinolone injection and topical imiquimod.

References

1. Goder M, et al. Cutaneous basal cell carcinoma arising within a keloid scar: a case report. *Onco Targets Ther.* 2016;9:4793-6.
2. Watson D, Panuganti B. Treating Scars in the Auricle Region. *Facial Plast Surg Clin Nort Am.* 2017;25(1):73-81.
3. Jacob SE, et al. Topical application of imiquimod 5% cream to keloids alters expression genes associated with apoptosis. *Br J Dermatol.* 2003;66:62-5.
4. Berman B, Kaufman J. Pilot study of the effect of postoperative imiquimod 5% cream on the recurrence rate of excised keloids. *J Am Acad Dermatol.* 2002;47(4 Suppl):S209-11.
5. Stashower ME. Successful treatment of earlobe keloids with imiquimod after tangential shave excision. *Dermatol Surg.* 2006;32(3):380-6.
6. Martin-García RF, Busquets AC. Postsurgical use of imiquimod 5% cream in the prevention of earlobe keloid recurrences: results of an open-label, pilot study. *Dermatol Surg.* 2005;31(11):1394-8.
7. Cação FM, Tanaka V, Messina MC. Failure of imiquimod 5% cream to prevent recurrence of surgically excised trunk keloids. *Dermatol Surg.* 2009;35(4):629-33.
8. Ragoowansi R, Cornes PG, Moss AL, Glees JP. Treatment of keloids by surgical excision and immediate postoperative single-fraction radiotherapy. *Plast Reconstr Surg.* 2003;111(6):1853-9.
9. Liu CL, Yuan ZY. Retrospective study of immediate postoperative electron radiotherapy for therapy-resistant earlobe keloids. *Arch Dermatol Res.* 2019;311(6):469-475.
10. Horton CE, Crawford J, Oakey RS. Malignant change in keloids. *Plast Reconstr Surg.* 1953;12(1):86-9.