ENDOSCOPIC RESECTION OF A NASAL DERMOID CYST WITH **CLOSED RHINOPLASTY APPROACH VIA INTERCARTILAGINOUS INCISION**

Pediatric Otolaryngology

Submitted : 13.08.2023 Accepted : 05.09.2023 Published : 05.09.2023

Mehmet Akif Alan^{11D}, Muhammed Furkan Işık^{11D}, Hilal Yücel^{11D}, Abitter Yücel^{11D}

¹ Sağlık Bilimleri Üniversitesi Konya Şehir Hastanesi

Özet

NAZAL DERMOİD KİST OLGUSUNUN INTERKARTILAJINÖZ INSIZYON ILE KAPALI RİNOPLASTİ YAKLASIMIYLA ENDOSKOPİK REZEKSİYONU

Nazal dermoidler genellikle orta hatta, yavaş büyüyen bir nazal kitle ile ortaya çıkarlar ve intrakraniyal enfeksiyon risklerinin yüksek olması nedeniyle önerilen tedavi cerrahi eksizyondur. Bu çalışmada 2 yaşında bir erkek çocukta 1.2 cm çapında yüzeyel nazal dermoid kistin kapalı rinoplasti yaklaşımı ile interkartilajinöz insizyonla endoskopik rezeksiyonu sunuldu. Bu, ekstradural bir nazal dermoid kistin kapalı rinoplasti yaklaşımıyla endoskopik olarak rezeke edildiği nadir bir olgudur. Yüzeyel, komplike olmayan, ekstrakraniyal dermoid kistlerde kapalı rinoplasti yaklaşımı ile mükemmel kozmetik ve cerrahi sonuçlar elde edilebilir.

Anahtar kelimeler: dermoid kist. endoskopi, rinoplasti

Introduction

Nasal dermoid cysts are rare congenital malformations with an incidence of 1/20,000-1/40,000 and the most common type of nasofrontal midline abnormality [1]. They usually present as a slow-growing midline nasal mass at birth, or they can manifest at any age. In some cases, they might be complicated with fistulas and sebaceous discharge, and a needle-like orifice with hair protrusion could be signs of nasal dermoid cysts [2]. In a current classification, there are four types of nasal dermoid; superficial, intraosseous, intracranial extradural, and intracranial intradural [3]. MRI is crucial for confirming the diagnosis, to determine the presence of a tract and intracranial involvement. CT could be complementary to evaluate nasal bone and the extent of intracranial involvement [3]. Surgical treatment is recommended because of cosmetic concerns, risk of intracranial infection, and susceptibility to enlargement[4]. Various surgical approaches for nasal dermoid cysts have been described including vertical nasal, transverse nasal, gull wing, bicoronal flap with frontonasal osteotomy, medial canthal (Lynch–Howarth), and external rhinoplasty approaches [5-7]. Excision of a nasal dermoid cyst without intracranial extension is the most preferred method. Endoscopy is usually used in cases with intracranial extension or skull base defects [4].

Abstract

ENDOSCOPIC RESECTION OF A NASAL DERMOID CYST WITH CLOSED RHINOPLASTY APPROACH VIA **INTERCARTILAGINOUS INCISION**

Nasal dermoids usually present with a slow growing midline nasal mass and surgical excision is the recommended treatment because of their high risk of intracranial infection. We present the case of a superficial nasal dermoid cyst with a diameter of 1.2 cm in a 2-year-old boy and was successfully resected endoscopically with closed rhinoplasty approach via intercartilaginous incision. This is a rare case in which an extradural nasal dermoid cyst was resected endoscopically via closed rhinoplasty approach. Excellent cosmetic and surgical outcomes might be achieved by closed rhinoplasty approach in superficial, uncomplicated, extracranial dermoid cysts.

Keywords: dermoid cyst, endoscopy, rhinoplasty

In this case report, a superficial nasal dermoid cyst with a diameter of 1.2 cm in a 2-year-old boy was successfully resected endoscopically with a closed rhinoplasty approach via the intercartilaginous incision. We presented the case with a clinical presentation, radiological images and a short surgical video. This is a rare case in which an extradural nasal dermoid cyst was resected endoscopically with a closed rhinoplasty approach.

Case Report

Parental consent was obtained for the publication of this case report. A 2-year-old boy came to our department complaining of painless swelling in the midline of the nose by his family.

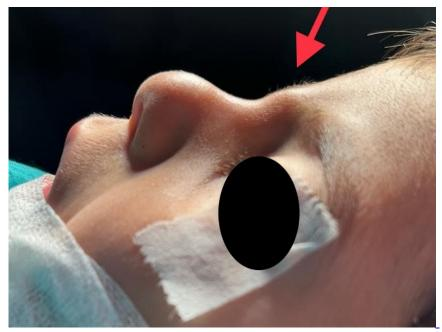

Figure 1A

Preoperative photograph of the patient, swelling of the mass could be seen on nasoglabellar region.

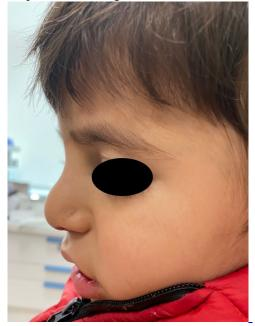

Figure 1B 3rd month postoperatively.

It was learned that the mass has been present since birth. There was no redness, discharge or increase in hair growth on the skin above and no history of previous infection. Ultrasonography revealed a sharply defined lobulated mass of approximately 12 mm under the skin of the glabella. MRI images demonstrated no intracranial involvement and bone erosion.

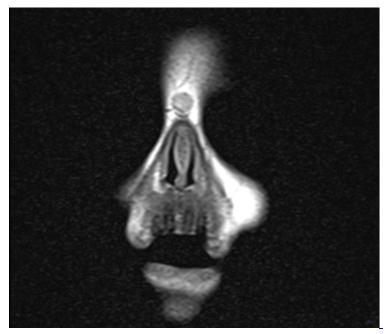

Figure 2A Coronal section T1-weighted MRI image.

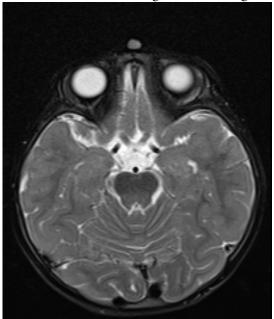

Figure 2B Axial section T2-weighted MRI image.

The senior author experienced in closed rhinoplasty and endoscopic endonasal surgery carried out the surgical procedure. A left-sided intercartilaginous incision was made. The nasal dorsum was reached through the upper lateral cartilage. The nasal skin was retracted, and a good view was obtained with the 0endoscope. Dissection was completed in the supra perichondrial and supraperiosteal planes up to the radix and glabella. The procerus muscle

fibers were then gently dissected and the cyst was exposed. A sharp elevator separated The cyst from the surrounding soft tissue and muscle fibers. The cyst was retracted upwards, and its base was evaluated. The cyst without bone erosion and intracranial extension was excised completely



Video 1 Surgical Video

. The intercartilaginous incision was sutured. External taping was applied to the radix and upper nasal dorsum. The patient was discharged the next day without any complications. No complications or recurrences were observed, and an excellent cosmetic result was achieved at 3-month follow-up.

Discussion

Nasal dermoid usually present as a midline nasal mass and may be complicated with a sinus opening and discharge of sebaceous material, and recurrent infection. Nasal dermoid may be challenging to excise. To prevent recurrence, surgical access should allow complete excision in all circumstances. However, surgical access should be balanced against cosmetic results [8]. The conventional midline nasal and modified Lynch-Howarth incisions are longestablished approaches. They both enable good exposure and, thus, straightforward dissection and resection. However, they both result in significant and obvious facial scarring, which may progress with age [9,10]. The external rhinoplasty approach offers excellent access to the nasal dorsum, facilitating gross resection of dermoid. However, the procedure causes a facial scar at the lower border of the nasal septum, not visible to the casual gaze [7]. In this case report, we performed endoscopic resection of a nasal dermoid cyst via the intercartilaginous incision. Compared to the other methods, this approach promises an excellent cosmetic result with a successful surgical outcome. This approach offers successful surgical outcomes,, with no skin incision, scarring, dressing, or short hospital stay. Also, our technique might be challenging in very large sizes, deeply located, complicated, and intracranial nasal dermoid. In a retrospective study by Hartley et al., dermoid cysts were located in the nasoglabellar region in 91 of 103 patients, and 90% were located extradural. Visible sinuses were observed in 66 out of 103 patients. All patients underwent surgery. Surgical and radiological concordance was 87%. Of 103 patients, 56 were treated with excision and direct closure, 37 with open rhinoplasty approach, 7 with bicoronal excision and craniotomy, and 3 with small window craniotomy [3]. In the study of Bradley et al. 61% of nasal dermoids were superficial, 16% extended to nasal cartilage, and 10% extended to nasal bone [11]. Since 60%-90% of nasal dermoids are classified as superficial, if there is no skin infection and fistulization, surgical procedure can

be performed with endoscopic closed rhinoplasty. If there is an intracranial extension, most of them can also be treated with the endoscopic endonasal approach. Manickavasagam et al. described a novel method to excise an extracranial dermoid cyst in a 2-year of a child via scalp incision. They resected a dermoid cyst with a diameter of 1 cm endoscopically, without any face incision [7]. In an observational study of Ni et al., all 11 patients with extracranial nasal dermoid cysts were operated on with midface incisions. Seven of these patients had superficial nasal dermoid cysts ranging in size from 5-10 mm [12]. It is clear that endoscopic resection through the intercartilaginous incision could have successful outcomes and excellent cosmetic results, especially in superficial cysts of 1.5 cm or smaller in size. As these patients are usually operated on during infancy and early childhood, a scar on the midface will affect them for their entire life. Although endoscopic resections without face incision may not be applied in all cases due to technical difficulties but may provide successful outcomes and excellent cosmetic results in small, well-circumscribed, uncomplicated dermoid cysts.

Conclusion

In this case report, a 1.2 cm diameter superficial nasal dermoid cyst was successfully resected endoscopically via intercartilaginous incision in a 2-year-old child. Excellent cosmetic results with successful surgical outcomes might be achieved by closed rhinoplasty approach in superficial located, well-circumscribed, uncomplicated, extracranial dermoid cysts.

References

- 1. Hughes GB et al. Management of the congenital midline nasal mass: a review. Head Neck Surg. 1980;2(3):222-33.
- 2. Reissis D et al. Craniofacial dermoid cysts. Yale J Biol Med. 2014;87(3):349-57.
- 3. Hartley BEet al. Nasal dermoids in children: a proposal for a new classification based on 103 cases at Great Ormond Street Hospital. Int J Pediatr Otorhinolaryngol. 2015;79(1):18-22.
- 4. Re M et al. Endonasal endoscopic approach for intracranial nasal dermoid sinus cysts in children. Int J Pediatr Otorhinolaryngol. 2012;76(8):1217-22.
- 5. Rogers GF et al. Frontonasal osteotomy to facilitate removal of an intracranial nasal dermoid. J Craniofac Surg. 2005;16(4):731-6.
- 6. Bloom DC et al. Imaging and surgical approach of nasal dermoids. Int J Pediatr Otorhinolaryngol. 2002;62(2):111-22.
- 7. Manickavasagam J et al. Endoscopic removal of a dermoid cyst via scalp incision. Laryngoscope. 2013;123(8):1862-4.
- 8. Locke R, Kubba H. The external rhinoplasty approach for congenital nasal lesions in children. Int J Pediatr Otorhinolaryngol. 2011;75(3):337-41.
- 9. Holzmann D et al. Surgical approaches for nasal dermal sinus cysts. Rhinology. 2007;45(1):31-5.
- 10. Weiss DD, Robson CD, Mulliken JB. Transnasal endoscopic excision of midline nasal dermoid from the anterior cranial base. Plast Reconstr Surg. 1998;102(6):2119-23.
- 11. Bradley PJ. The complex nasal dermoid. Head Neck Surg. 1983;5(6):469-73.
- 12. Ni K et al. Diagnosis and treatment of congenital nasal dermoid and sinus cysts in 11 infants: A consort compliant study. Medicine. 2020;99(21):e19435.