

WARTHIN-LIKE PAPILLARY CARCINOMA OF THE THYROID

TİROİDİN WARTHİN-BENZERİ PAPİLLER KARSİNOMU Baş Boyun Cerrahisi

Kabul: 01.09.2015 Yayın: 01.09.2015

Başvuru: 04.08.2015

Recep Bedir¹, Özlem Çelebi Erdivanlı¹, Rukiye Yılmaz¹, Başar Erdivanlı¹, İbrahim Şehitoğlu¹

¹ Recep Tayyip Erdoğan Üniversitesi Tıp Fakültesi

Özet

Tiroidin Warthin-benzeri tümörü son zamanlarda tanımlanan, tiroid papiller karsinomunun nadir görülen bir varyantıdır. Bununla birlikte lenfositik tirodit ile ilişkili olup, tükrük bezinin Warthin tümörüne histopatolojik bulguları benzerdir. Bundan dolayı kesin tanı histopatolojik inceleme ile konur. Prognozu klasik papiller karsinoma benzerdir. Biz 29 yaşında kadın hastada Warthin-benzeri papiller karsinom tanısı konan bir olguyu sunuyoruz.

Anahtar kelimeler: Warthin tümörü, Papiller karsinom Tiroid

Abstract

Warthin-like papillary carcinoma of the thyroid is a recently described rare variant of thyroid papillary carcinoma. Although it is commonly associated with lymphocytic thyroiditis, the histopathologic features resemble the Warthin tumor of the salivary gland. Therefore, the final diagnosis is confirmed by histopathological examination. The prognosis is similar to conventional papillary carcinoma. We present a case of Warthin-like papillary thyroid carcinoma in a 29-years-old woman.

Keywords: Warthin tumor, Papillary carcinoma Thyroid

Introduction

Warthin-like papillary carcinoma of the thyroid is a recently described rare variant of thyroid papillary carcinoma. It's most prominent histologic property is its papillary structure, formed by neoplastic cells, which have lenfoid stroma, and oncocytic papillary carcinomatous nuclear properties [1]. This tumour was first defined by Apel and colleagues in 1995, and named after its morphologic appearance resembling Warthin tumour of the salivary gland [2]. ITs prognosis is similar to classical papillary carcinoma [3-6]. We present a case of Warthin-like papillary thyroid carcinoma in a 29-year-old female patient and describe the clinicopathological features along with the differential diagnosis of this rare variant.

Case Report

A 29 years old female patient presented to the general surgery clinic with a neck mass, growing over the last year. Ultrasonography (USG) of the neck revealed a large thyroid gland, a 20x15 mm large hyperechoic nodule in the left lobe with complete peripheral halo and significant vascularization. There were no enlarged lymph nodes. There was no previous exposure to radiation. Thyroid function test results were normal. However, anti-TPO antibody levels were found to be increased (312.0 UI/ml, range: 0.0-10.0 UI/ml). These findings were consistent with chronic otoimmune thyroiditis.

A fine needle aspiration of the nodule showed papillary structures lined by wide cells with granular cytoplasm, which form irregular clusters within a lymphocyte-rich stroma with cytologic findings of classical papillary carcinoma (Figure 1a-1b). Due to cytologic malignant characteristics, total thyroidectomy was performed. Macroscopic examination of the total thyroidectomy material showed a 20x15 mm solid, white-greyish mass with

Sorumlu Yazar: Recep Bedir, Recep Tayyip Erdoğan Üniversitesi Tıp Fakültesi Recep Tayyip Erdoğan Üniversitesi Tıp Fakültesi,Patoloji Anabilim Dalı rbedir@mynet.com

Entcase 2015;2:68 Sayfa 1/4



regular contours, located at the left lobe, confined to the thyroid capsule. Microscopic examination showed a tumour formed by papillary and follicular structures, including neoplastic cells with prominent germinal centers outlined by lenfoid stroma, abundant granular eosinophillic cytoplasm, pseudoinclusions and nuclear grooves (Figure 1c-1d). Immunohistochemical examination showed positive staining with cytokeratin 19 (CK19) and Hector Battifora Mesothelial Cell (HBME-1) (Figure 2a-2b). The surrounding thyroid tissue showed features of lymphocytic thyroiditis, and a 2 mm size follicular variant of papillary microcarcinoma. There was no lymphatic vascularization, and the final diagnosis was Warthin-like papillary thyroid carcinoma. The patient received radioactive iodine therapy. At one year follow up, the patient was disease free and thyroglobulin levels were undetectable.

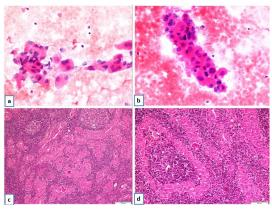

Figure 1

1a-1b: FNA cytology shows irregular papillary clusters and follicular cells with pleomorphic abundant granular cytoplasm, pseudonuclear inclusions and nuclear grooves (HE, x400). 1c: Tumor shows prominent lympocytic infiltration in the stalks of the papillary folds (HE, x100). 1d: Tumor shows neoplastic oncocytic cells with clear nuclei, intranuclear pseudoinclusions and nuclear grooves lining the papillary folds (HE, x200)

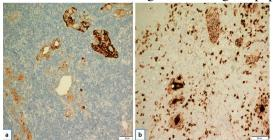

Figure 2

2a: Tumor cells were positively stained with CK19 (x200). 2b: Tumor cells were positively stained with HBME-1 (x200)

Discussion

Warthin-like papillary carcinoma is rarely encountered variant of papillary carcinoma of the thyroid [1]. Compared to classical papillary carcinomas, they appear at younger ages and in women. Among the 54 patients reviewed in the current literature, the mean age was 50 years and there were only five males. Its clinical presentation is not different than the other differentiated thyroid tumours. If the tumour is small, signs and symptoms may be subtle. If the tumour enlarges, thyroid gland may become palpable, and dysphagia may occur. Clinical signs and thyrid hormone levels depend on the presence and severity of thyroiditis. Also, USG and computerized tomographic (CT) findings are not different than the classical papillary carcinoma [7].

Fine needle aspiration may aid in the diagnosis of Warthin-like papillary carcinoma [8]. Cytologic features may show follicular cell clusters and papillary fragments with fibrovascular cores, and a predominance of lymphocytes

Entcase 2015;2:68 Sayfa 2/4



and plasma cells a with bloody background. Follicular cells may show characteristic features of classical papillary carcinoma (nuclear chromatin clearing, grooves, membrane thickening, and intranuclear pseudoinclusions) and oncocytes (round nuclei with coarse chromatin and prominent nucleoli). All these findings suggested a diagnosis of classical papillary carcinoma, Hashimoto's thyroiditis, or both [7]. Intranuclear inclusions are known to be scarce in Hashimoto's thyroiditis, yet sometimes pseudoinclusions may appear as formalin fixation artefacts, too [8]. As for cellular atypia, oncocytic changes, and nuclear grooves, they may be observed in the absence of follicular cells with pseudoinclusions, and in some other benign cases [9]. All of these factors should be kept in mind to prevent a mistaken diagnosis. It should not be forgotten that Warthin-like papillary carcinoma may also resemble follicular adenoma or carcinoma with oncocytic changes, in the absence of ground-glass appearance and papillary structures [8].

Histological appearance of Warthin-like papillary carcinoma may resemble other variants of papillary carcinoma, such as tall cell or columnar cell variants, both of which are more aggressive compared to papillary carcinoma. Medullary carcinoma, too, may show oncocytic changes. Hurthle cell carcinoma of the thyroid has a worse prognosis compared to papillary carcinoma, and shows prominent oncocytic changes, while it lacks nuclear characteristics of the papillary carcinoma. Warthin-like papillary carcinoma may be differentiated from all these variants by the presence of papillary stalks within a lymphocytic stroma [1].

Just like the classical papillary carcinoma, both of these variants are positive for CK19, HBME-1, Galectin-3, TTF-1, and thyroglobulin [7]. The specimen obtained from our patient was positive for CK19 and HBME-1. However, since the role of immunohistochemical methods is limited in the diagnosis of Hurthle cell and tall cell thyroid cancers, an obvious morphological pattern may suffice for the diagnosis.

Based on the current literature, prognosis of Warthin-like papillary carcinoma is similar to the classical variant papillary carcinoma. All cases resolved with cure, however, few reports included patient follow up longer than 3 years. This variant has a low rate of lymph node metastasis. Current literature reports lymph node metastasis in only 12 out of 54 cases (22%), and a lower rate of lymph node metastasis compared to the classical variant [4, 7]. If the metastatic lymph node is closely associated with the thyroid gland, it may be difficult to diagnose the metastasis due to the lymphocytic stroma [10]. Only two cases with focal anaplastic changes were reported, and both of them showed good prognosis [11, 12].

Treatment of Warthin-like papillary carcinoma is similar to the classical variant papillary carcinoma. The absolute diagnosis of this tumour requires histopathological examination of the thyroidectomy material. Treatment includes raidoactive iodine therapy after resection of the tumor.

Conclusion

Warthin-like papillary carcinoma is a recently defined, rare variant of thyroid papillary carcinoma, and is frequently associated with lymphocytic thyroiditis. Fine needle aspiration may aid in the preoperative diagnosis. Due to the presence of oncocytes and lymphocytic infiltration, it possesses diagnostic difficulties to distinguish from lesions of thyroid, both benign and malignant The absolute diagnosis requires histopathological examination of the total thyroidectomy material. Although its prognosis is very good, long term patient follow up data are needed to have a better understanding of its biological behaviour.

References

- 1. Erşen A, et al. Warthin-like papillary carcinoma of the thyroid: a case series and review of the literature. Turk Patoloji Derg. 2013;29(2):150-5
- 2. Apel RL, Asa SL, LiVolsi VA. Papillary Hurthle cell carcinoma with lymphocytic stroma: "Warthin-like

Entcase 2015;2:68 Sayfa 3/4



- tumor" of the thyroid. Am J Surg Pathol. 1995;19(7):810-4.
- 3. Vera-Sempere FJ, Prieto M, Camanas A: Warthin-like tumor of the thyroid: A papillary carcinoma with mitochondrion-rich cells and abundant lymphoid stroma. A case report. Pathol Res Pract. 1998;194(5):341-7.
- 4. D'Antonio A,et al. Warthin-like tumour of the thyroid gland: RET/PTC expression indicates it is a variant of papillary carcinoma. Histopathology. 2000;36(6):493-8.
- 5. Ludvikova M,et al. Oncocytic papillary carcinoma with lymphoid stroma (Warthin-like tumour) of the thyroid: A distinct entity with favourable prognosis. Histopathology. 2001;39 (1):17-24.
- 6. Jun HH, et al. Warthin-like variant of papillary thyroid carcinoma: single institution experience. ANZ J Surg. 2014 Jul 1. doi: 10.1111/ans.12725. [Epub ahead of print]
- 7. Paliogiannis P, Attene F, Trogu F, Trignano M. Warthin-like papillary carcinoma of the thyroid gland: case report and review of the literature. Case Rep Oncol Med. 2012;2012:689291.
- 8. Chong Y, Suh S, Kim TJ, Lee EJ. Fine Needle Aspiration Cytology of Warthin-like Papillary Thyroid Carcinoma: A Brief Case Report. Korean J Pathol. 2014;48(2):170-3.
- 9. Yousef O, Dichard A, Bocklage T. Aspiration cytology features of the warthin tumor-like variant of papillary thyroid carcinoma: a report of two cases. Acta Cytol. 1997;41(4 Suppl):1361-8.
- 10. Baloch ZW, LiVolsi VA. Warthin-like papillary carcinoma of the thyroid. Arch Pathol Lab Med. 2000;124(8):1192-5.
- 11. Amico P, et al. Warthin tumor like papillary thyroid carcinoma with a minor dedifferentiated component: report of a case with clinicopathologic considerations. Case Rep Med. 2010;2010:495281.
- 12. Lam KY, Lo CY, Wei WI. Warthin tumor-like variant of papillary thyroid carcinoma: a case with dedifferentiation (anaplastic changes) and aggressive biological behavior. Endocr Pathol. 2005;16(1):83-9.

Entcase 2015;2:68 Sayfa 4/4